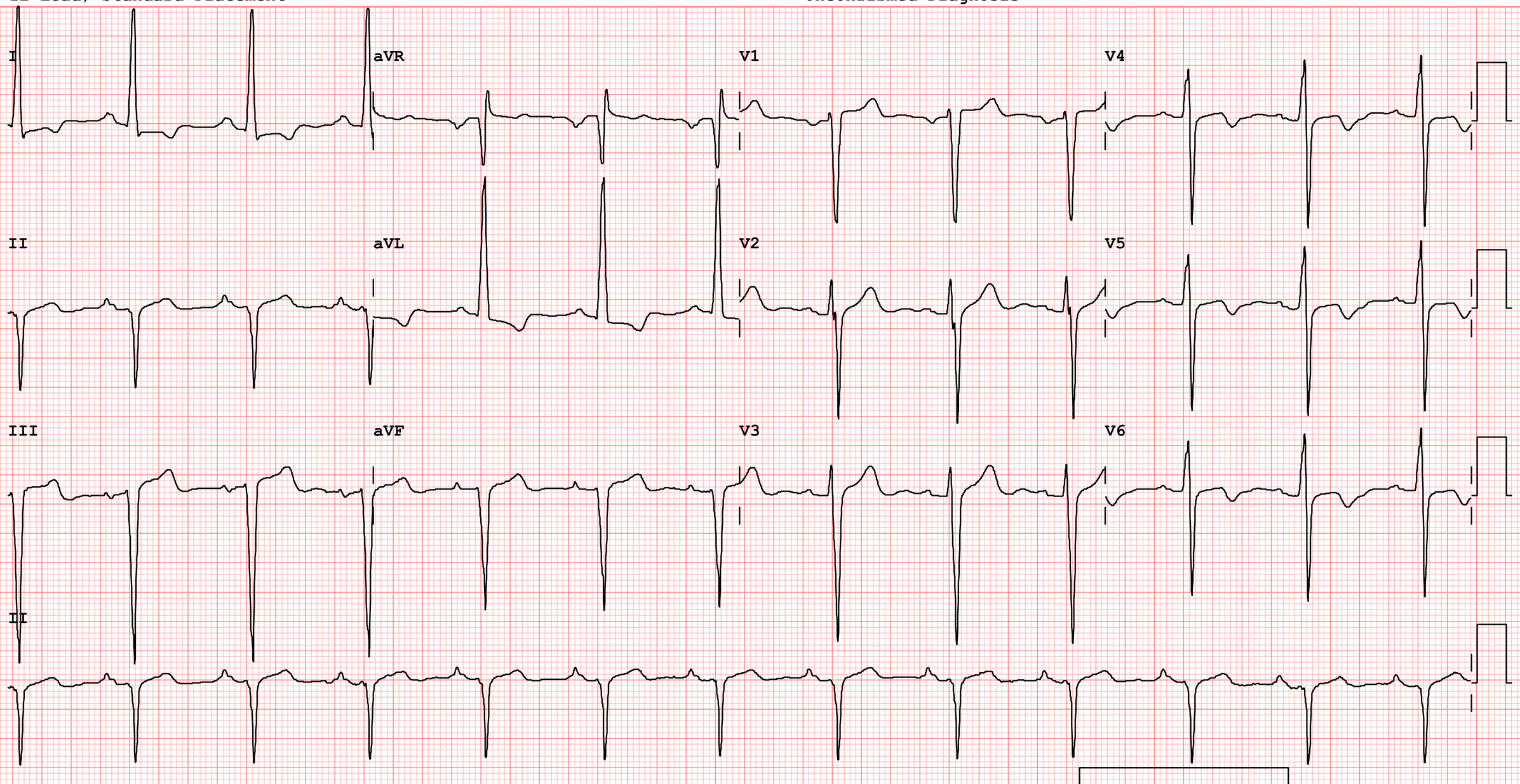
AKUNURI AJAY 08/10/2021 18:58:30

38 Years Male SRINIVASA HEART CENTRE,HNK,WGL.

Rate	75	. SINUS RHYTHM.....normal P axis, V-rate 50- 99
RR	800	. PROBABLE LEFT ATRIAL ENLARGEMENT.....P >50mS, <-0.10mV V1
PR	190	. ABNORMAL R-WAVE PROGRESSION, LATE TRANSITION.....QRS area<0 in V5/V6
QRSD	111	. LVH WITH IVCD, LAD AND SECONDARY REPOL ABNRM.....multi-criteria, wQRSd, abnr ST-T
QT	395	
QTcB	442	
QTcF	426	
--AXIS--		
P	15	
QRS	-51	
T	117	

- ABNORMAL ECG -

12 Lead; Standard Placement Unconfirmed Diagnosis



Device: Speed: 25 mm/sec Limb: 10 mm/mV Chest: 10.0 mm/mV F 60~ 0.15-150 Hz 100B CL? P?